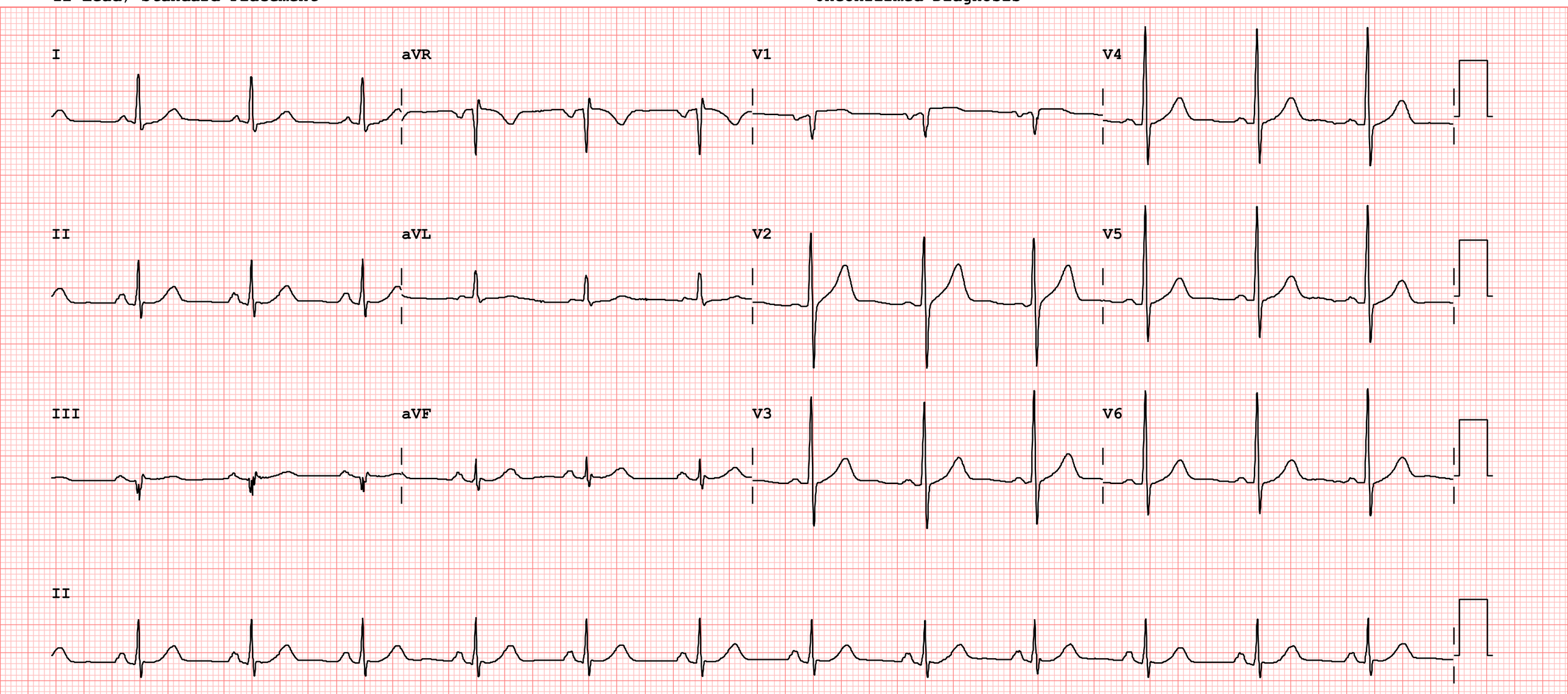
SYED ANKOOSH 05/10/2021 18:58:25

67 Years Male SRINIVASA HEART CENTRE,HNK,WGL.

Rate	75	. SINUS RHYTHM	normal P axis, V-rate 50- 99
RR	800	. PROBABLE LEFT ATRIAL ENLARGEMENT	P >50mS, <-0.10mV V1
PR	146	. ABNORMAL R-WAVE PROGRESSION, EARLY TRANSITION	QRS area>0 in V2
QRSD	71	. MINIMAL ST ELEVATION, ANTERIOR LEADS	ST >0.10mV, V1-V4
QT	368		
QTcB	411		
QTcF	396		
--AXIS--			
P	55		
QRS	17		
T	44		

- BORDERLINE ECG -

12 Lead; Standard Placement Unconfirmed Diagnosis



Device: Speed: 25 mm/sec Limb: 10 mm/mV Chest: 10.0 mm/mV F 60~ 0.15-150 Hz 100B CL P?